

iii.

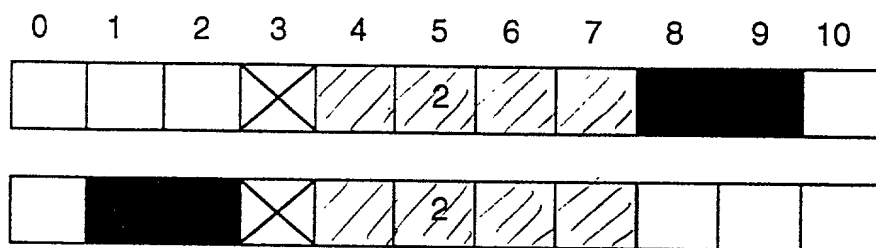

Figure 1

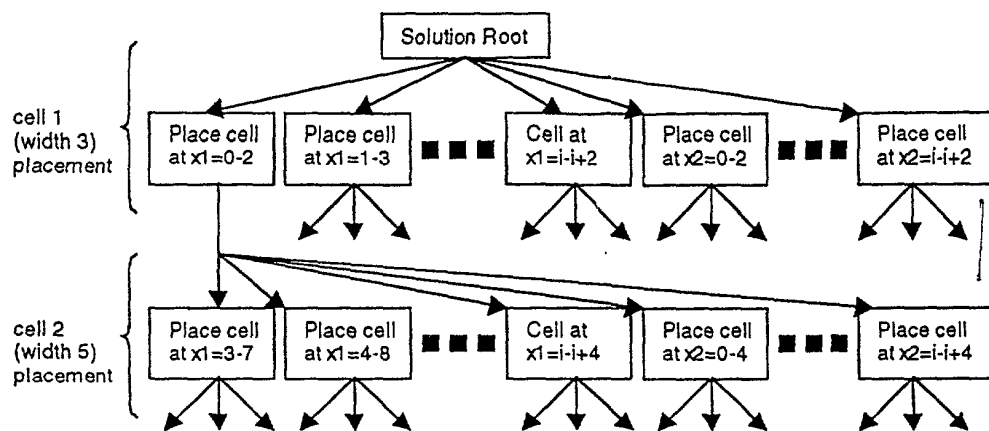

Figure 2

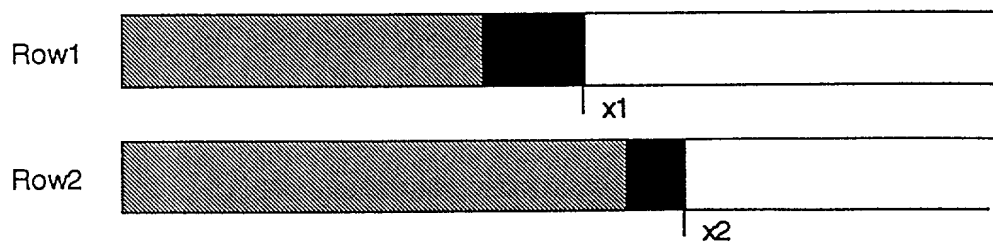

Figure 3

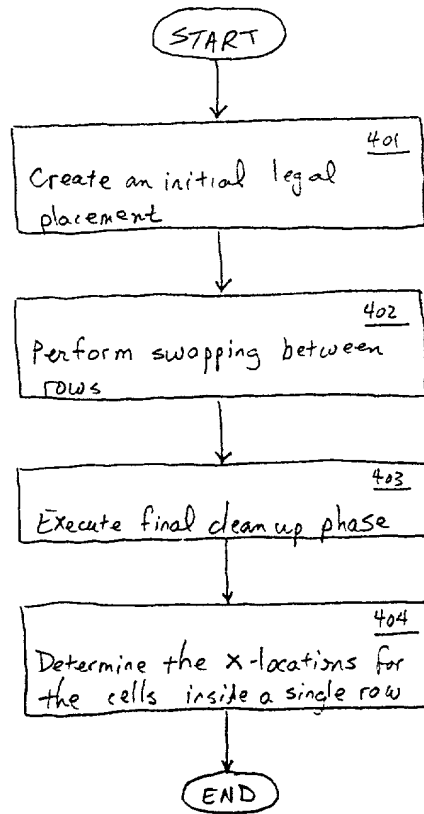

Figure 4

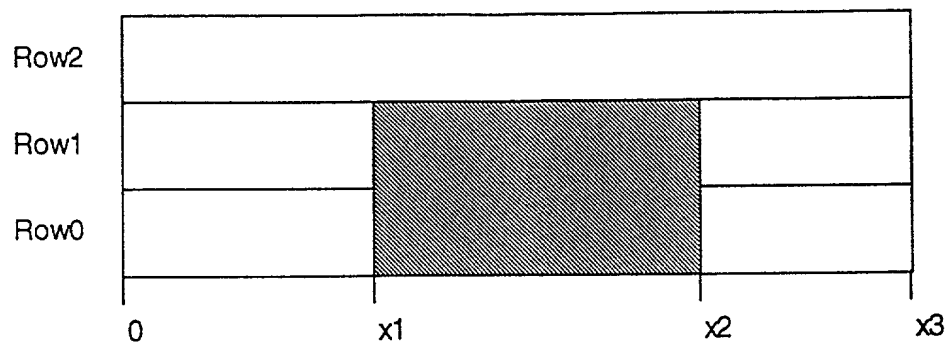

Figure 5

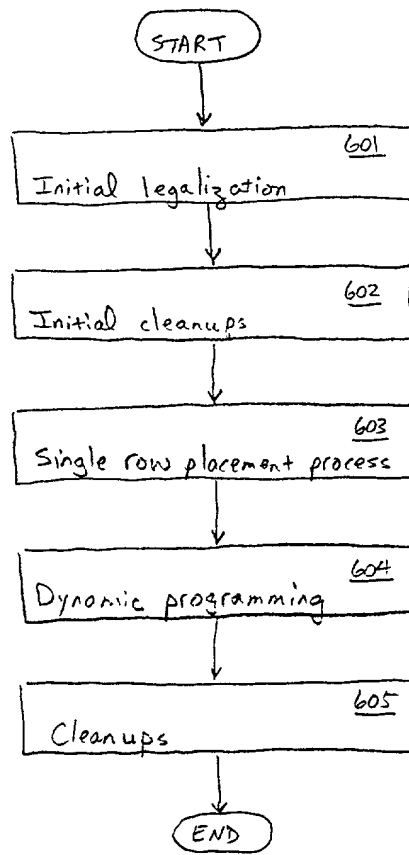

Figure 6



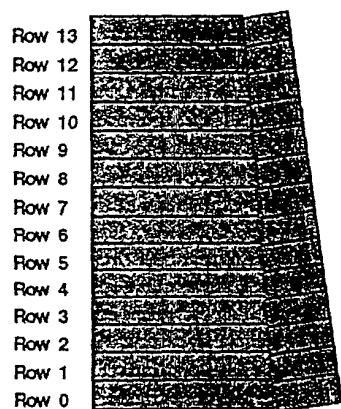

701

Figure 7

3

Figure 8

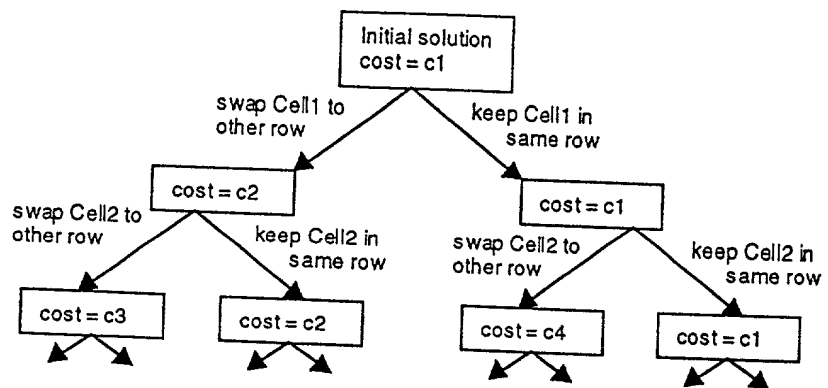

Figure 9

Move cell1 (width=2) from row2 into row1



		 C1				C2				
-5	-4	-3	-2	-1	0	1	2	3	4	5

Move cell2 (width=2) from row1 into row2



		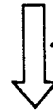 C1 or C4				C2				C3
-5	-4	-3	-2	-1	0	1	2	3	4	5

Figure 10

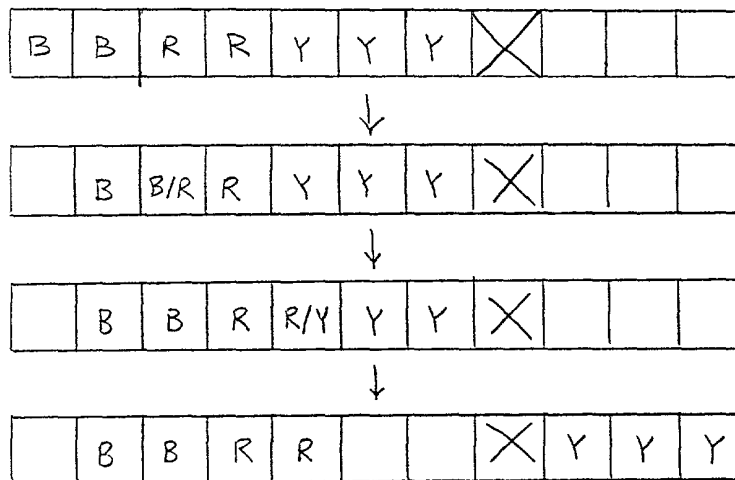

Figure 11

0	1	2	3	4	5	6	7	8	9	10	11
B	B	B				X	X				

0	0	0	0
---	---	---	---

P	P	P
---	---	---

Figure 12

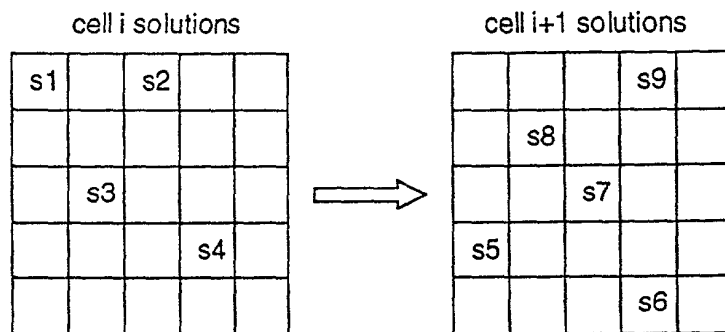

Figure 13

Figure 1 consists of two horizontal bar charts, Row 1 and Row 2, illustrating the distribution of 15 units. Both charts have a scale from 0 to 15 with major ticks at 0, 5, 10, and 15. Row 1 shows a distribution where the first 11 units are shaded (x1=11) and the remaining 4 units are white. Row 2 shows a distribution where the first 15 units are shaded (x2=15) and the remaining 1 unit is white.

Figure 14

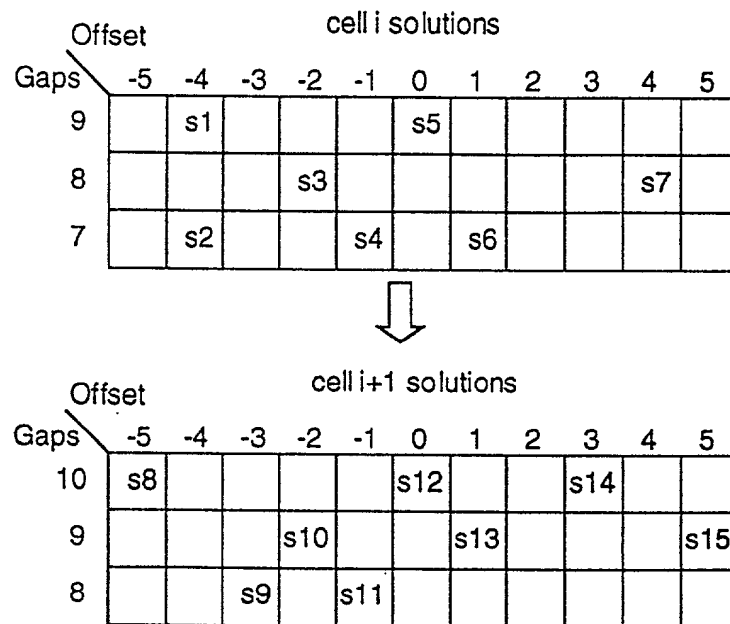

Figure 15

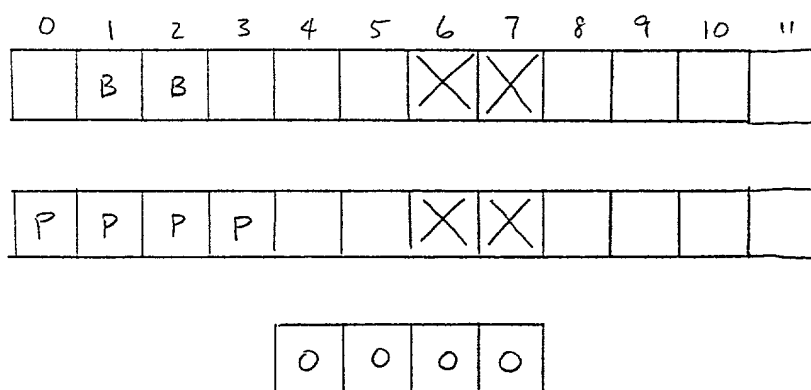

Figure 16

0	1	2	3	4	5	6	7	8	9	10	11
P	P	P	P	X		B	B				

						B	B				
--	--	--	--	--	--	---	---	--	--	--	--

Offset=0, Gaps=5, $x1/x2=7$

0	1	2	3	4	5	6	7	8	9	10	11
B	B	X	X	X		B	B				

				P	P	P	P				
--	--	--	--	---	---	---	---	--	--	--	--

Offset=0, Gaps=5, $x1/x2=8$

Figure 17

Figure 18

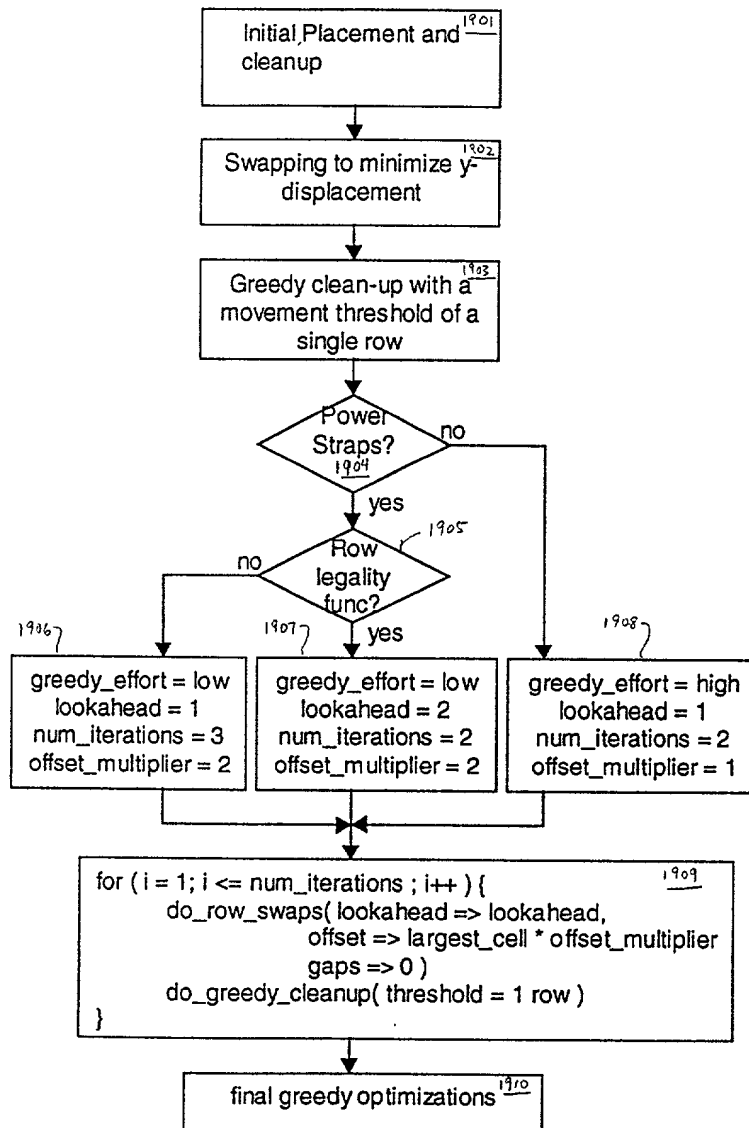

Figure 19

A high-contrast, black and white image showing a dense, textured surface, possibly a wall or a large object, with a bright, irregularly shaped area in the lower right corner. The image is heavily degraded with noise and artifacts, making it difficult to discern specific details. The bright area in the lower right corner appears to be a reflection or a light source, contrasting sharply with the dark, textured background. The overall appearance is grainy and noisy, typical of a low-quality photocopy or a heavily processed image.

General Information		Demographics		Clinical History		Physical Examination		Laboratory Studies		Imaging Studies		Treatment		Outcome			
Item	Value	Item	Value	Item	Value	Item	Value	Item	Value	Item	Value	Item	Value	Item	Value		
Age	45	Sex	Male	Chief Complaint	Headache	Weight	180	Temperature	38.5	White Blood Count	12,000	CT Scan	Normal	Medication	Aspirin	Response	Partial
Height	180	Occupation	Teacher	Duration	2 weeks	Blood Pressure	120/80	Pulse	90	Hemoglobin	15	MRI	Normal	Dosage	325 mg	Follow-up	1 month
Weight	180	Education	High School	Location	Frontal	Respiratory Rate	18	Diastolic	80	Platelet Count	150,000	Angiogram	Normal	Side Effects	None	Discharge	Home
Temperature	38.5	Marital Status	Married	Severity	Moderate	Oxygen Saturation	98%	Systolic	120	Urea Nitrogen	10	Biopsy	Normal	Admission	Emergency	Referral	Neurology
Pulse	90	Children	2	Associated Symptoms	Nausea	Heart Rate	75	Diastolic	80	Creatinine	1.2	Surgery	None	Consultation	Neurology	Notes	Headache resolved
Respiratory Rate	18	Smoking History	Non-smoker	Previous Episodes	None	Stroke	None	Systolic	120	Glucose	100	Prognosis	Good	Discharge	Home	Summary	Headache resolved
Oxygen Saturation	98%	Alcohol Consumption	Occasional	Family History	None	Seizures	None	Diastolic	80	Calcium	10	Recommendations	Aspirin	Follow-up	1 month	Conclusion	Headache resolved
Heart Rate	75	Exercise Tolerance	Good	Genetic Testing	None	Stroke	None	Systolic	120	Potassium	4.5	Prevention	Aspirin	Notes	Headache resolved	Final	Headache resolved
Stroke	None	Stress Management	Good	Immunization Status	Up to date	Seizures	None	Diastolic	80	Sodium	140	Education	Aspirin	Summary	Headache resolved	Outcome	Headache resolved
Seizures	None	Support System	Good	Consent	Obtained	Stroke	None	Systolic	120	Cholesterol	200	Discharge	Home	Conclusion	Headache resolved	Final	Headache resolved
Stroke	None	Insurance Status	Medicaid	Signature	Obtained	Seizures	None	Diastolic	80	Triglycerides	150	Follow-up	1 month	Summary	Headache resolved	Outcome	Headache resolved
Seizures	None	Referral Source	Primary Care	Date	10/1/2023	Stroke	None	Systolic	120	HDL	50	Notes	Headache resolved	Conclusion	Headache resolved	Final	Headache resolved
Stroke	None	Referral Source	Primary Care	Physician	Dr. Smith	Seizures	None	Diastolic	80	LDL	100	Discharge	Home	Summary	Headache resolved	Outcome	Headache resolved
Seizures	None	Referral Source	Primary Care	Physician	Dr. Smith	Stroke	None	Systolic	120	Cholesterol	200	Follow-up	1 month	Conclusion	Headache resolved	Final	Headache resolved
Stroke	None	Referral Source	Primary Care	Physician	Dr. Smith	Seizures	None	Diastolic	80	Triglycerides	150	Notes	Headache resolved	Summary	Headache resolved	Outcome	Headache resolved
Seizures	None	Referral Source	Primary Care	Physician	Dr. Smith	Stroke	None	Systolic	120	HDL	50	Discharge	Home	Conclusion	Headache resolved	Final	Headache resolved
Stroke	None	Referral Source	Primary Care	Physician	Dr. Smith	Seizures	None	Diastolic	80	LDL	100	Follow-up	1 month	Summary	Headache resolved	Outcome	Headache resolved
Seizures	None	Referral Source	Primary Care	Physician	Dr. Smith	Stroke	None	Systolic	120	Cholesterol	200	Notes	Headache resolved	Conclusion	Headache resolved	Final	Headache resolved
Stroke	None	Referral Source	Primary Care	Physician	Dr. Smith	Seizures	None	Diastolic	80	Triglycerides	150	Discharge	Home	Summary	Headache resolved	Outcome	Headache resolved
Seizures	None	Referral Source	Primary Care	Physician	Dr. Smith	Stroke	None	Systolic	120	HDL	50	Follow-up	1 month	Conclusion	Headache resolved	Final	Headache resolved
Stroke	None	Referral Source	Primary Care	Physician	Dr. Smith	Seizures	None	Diastolic	80	LDL	100	Notes	Headache resolved	Summary	Headache resolved	Outcome	Headache resolved
Seizures	None	Referral Source	Primary Care	Physician	Dr. Smith	Stroke	None	Systolic	120	Cholesterol	200	Discharge	Home	Conclusion	Headache resolved	Final	Headache resolved
Stroke	None	Referral Source	Primary Care	Physician	Dr. Smith	Seizures	None	Diastolic	80	Triglycerides	150	Follow-up	1 month	Summary	Headache resolved	Outcome	Headache resolved
Seizures	None	Referral Source	Primary Care	Physician	Dr. Smith	Stroke	None	Systolic	120	HDL	50	Notes	Headache resolved	Conclusion	Headache resolved	Final	Headache resolved
Stroke	None	Referral Source	Primary Care	Physician	Dr. Smith	Seizures	None	Diastolic	80	LDL	100	Discharge	Home	Summary	Headache resolved	Outcome	Headache resolved
Seizures	None	Referral Source	Primary Care	Physician	Dr.												

Before detailed placement

Figure 21

Figure 22

Figure 23

Figure 24

Figure 25

Figure 28

Figure 28